1/6

EYE WITH COMBINATION
PLUS AND MINUS IOL



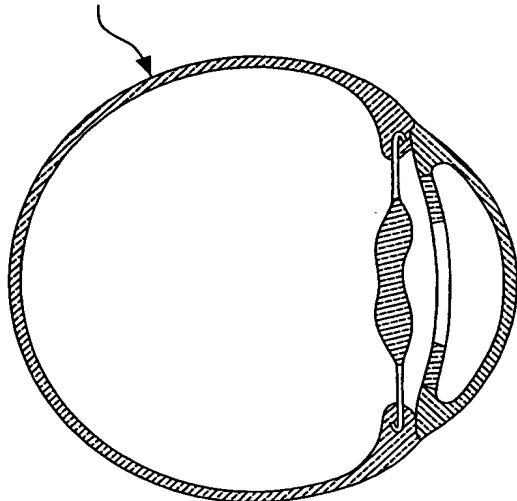

PLUS POWER
SPECTACLE LENS

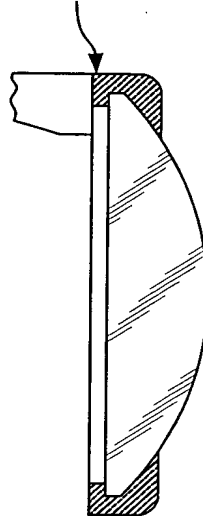

FIG. 1
PRIOR ART

NATURAL EYE &
SUPPLEMENTAL IOL



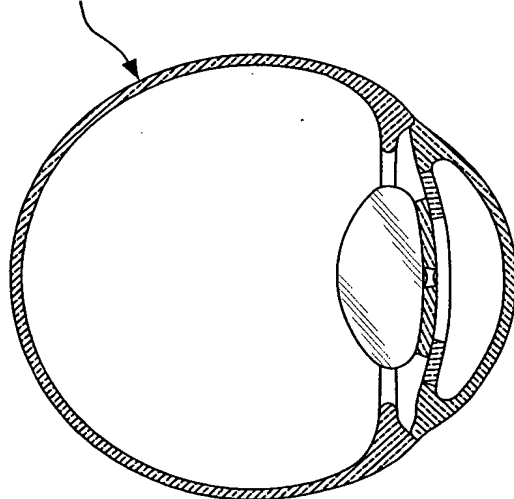

PLUS POWER
SPECTACLE LENS

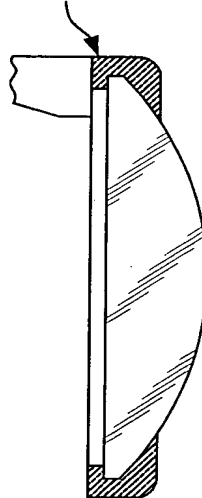

FIG. 2
PRIOR ART

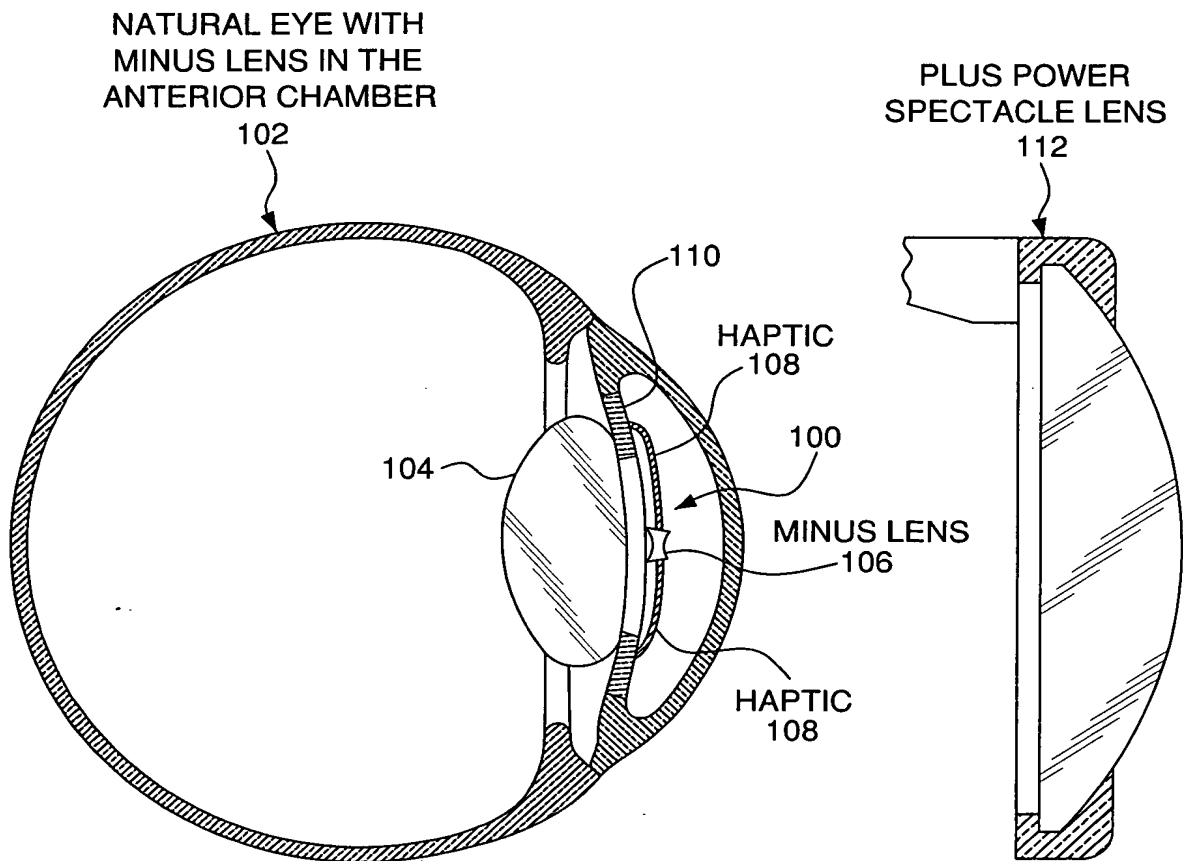

FIG. 3

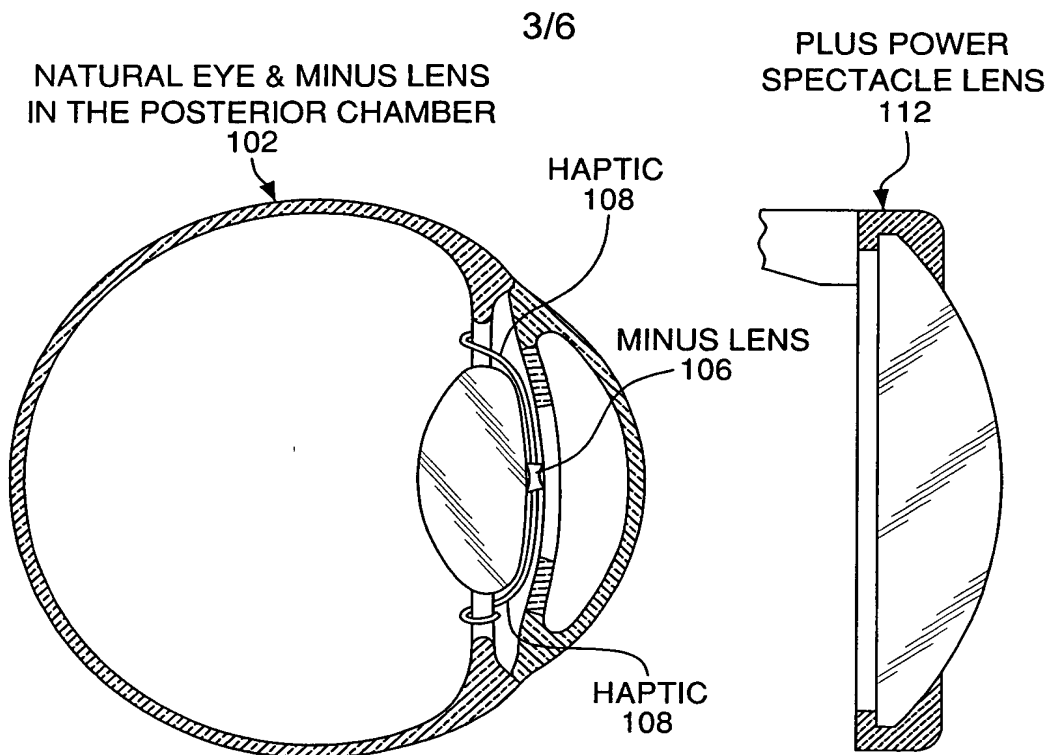

FIG. 4

NATURAL LENS WITH A MINUS
LENS IN THE ANTERIOR
CHAMBER AND A PLUS LENS
IMPLANTED IN THE CORNEA

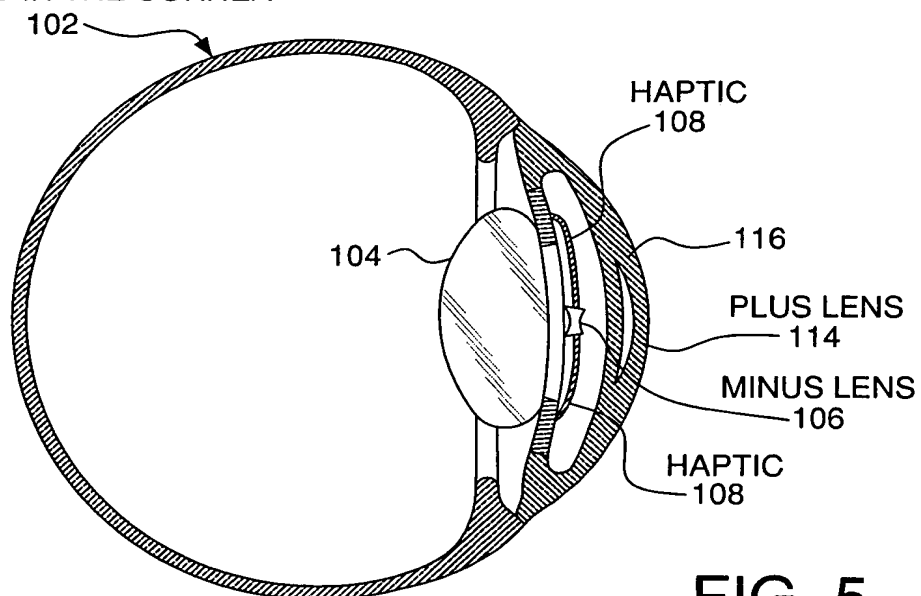

FIG. 5

NATURAL LENS WITH A MINUS
LENS IN THE ANTERIOR CHAMBER
AND A PLUS LENS PARTIALLY
RECEIVED IN THE CORNEA

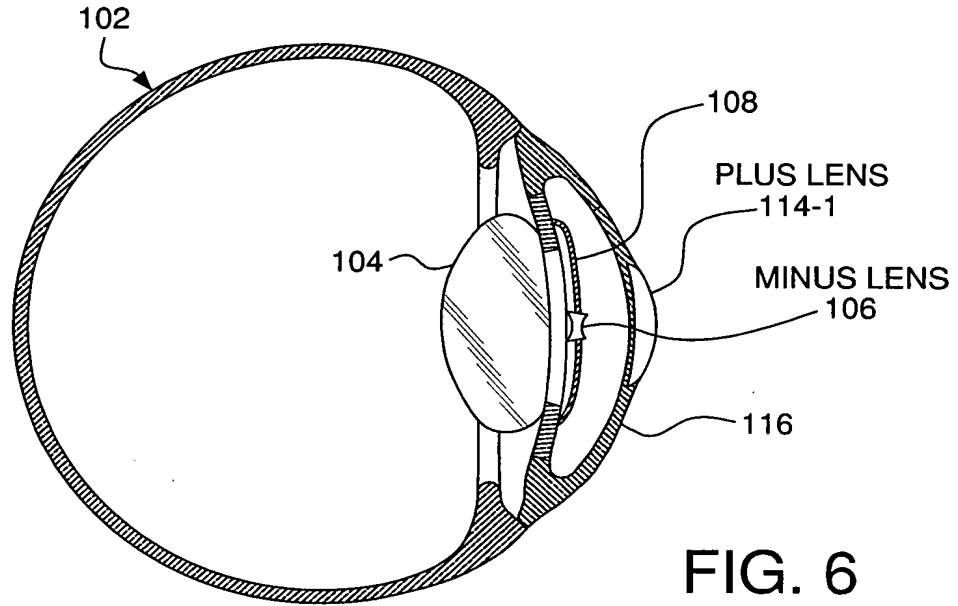

FIG. 6

NATURAL LENS WITH A MINUS
LENS IMPLANTED IN THE CORNEA

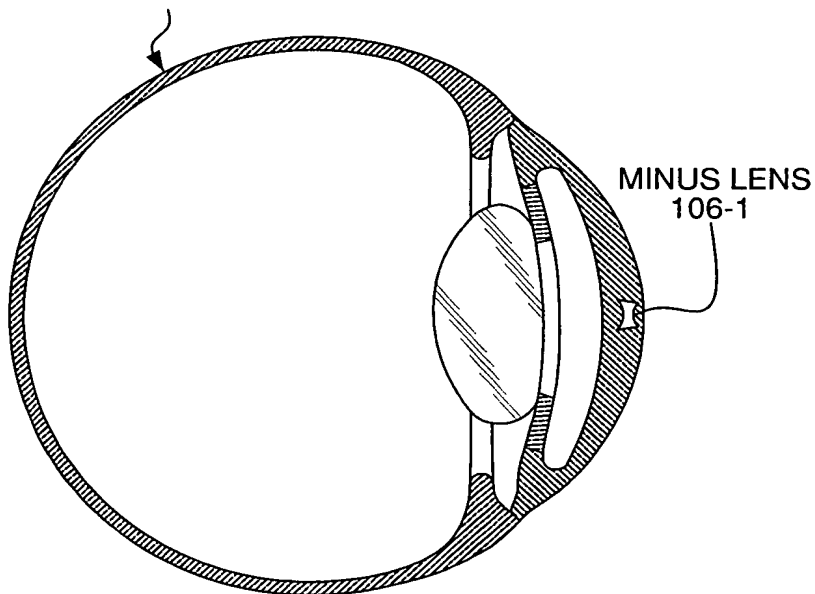

FIG. 7

PLUS POWER
SPECTACLE LENS
112



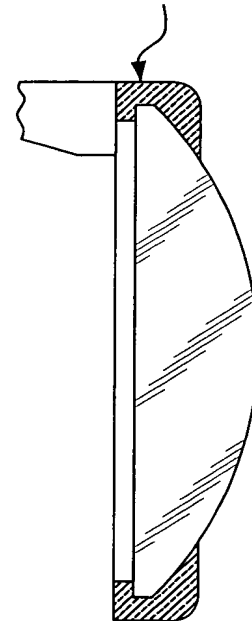

5/6

NATURAL LENS WITH ONE MINUS LENS
IN THE ANTERIOR CHAMBER AND A
SECOND MINUS LENS IMPLANTED IN
THE CORNEA

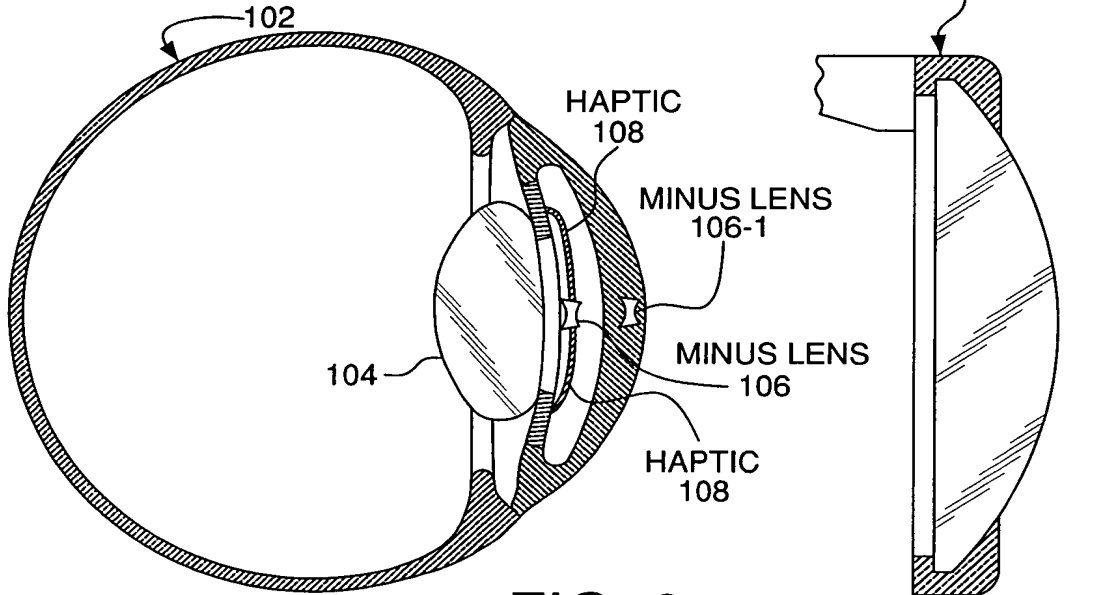

FIG. 8

NATURAL LENS WITH ONE MINUS LENS
IN THE ANTERIOR CHAMBER AND A
SECOND MINUS LENS IMPLANTED IN
THE CORNEA

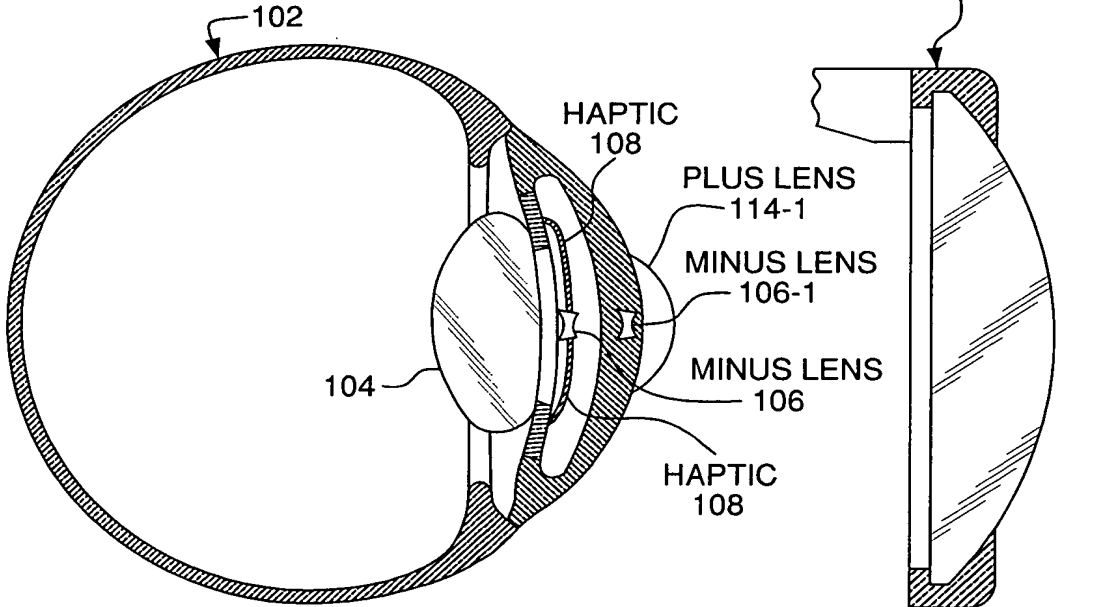

FIG. 9

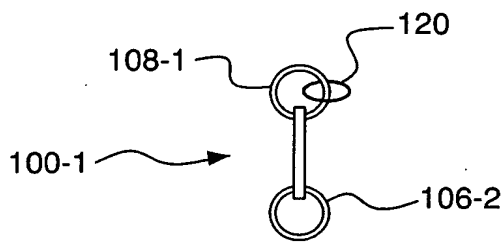

FIG. 10

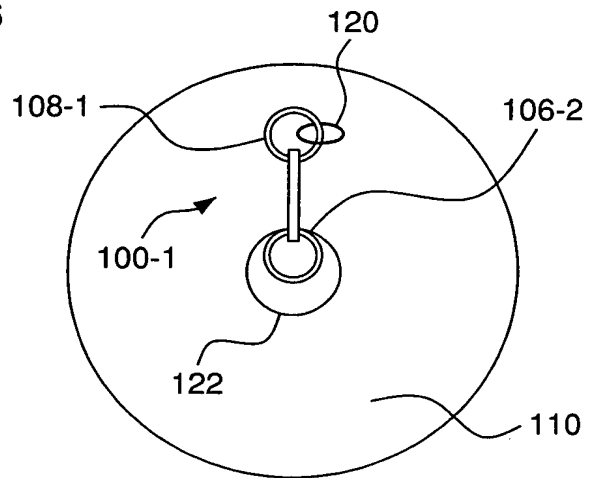

FIG. 11

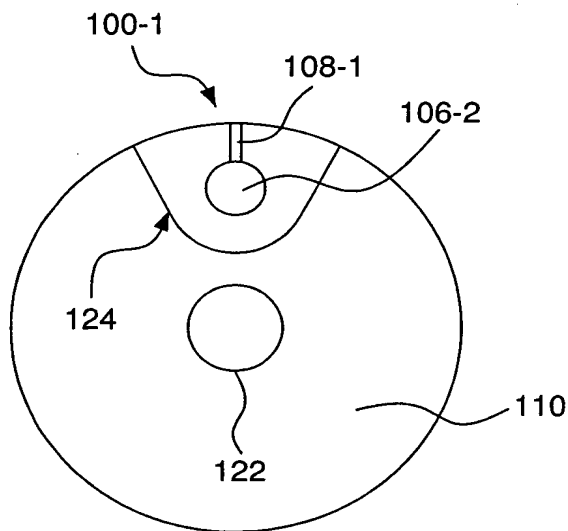

FIG. 12

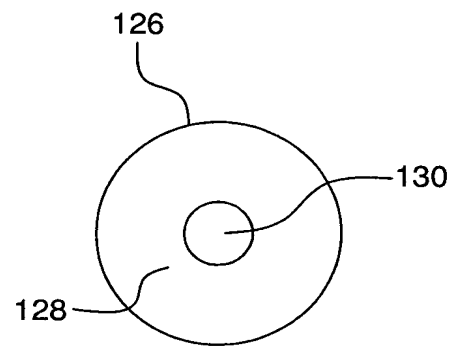

FIG. 13

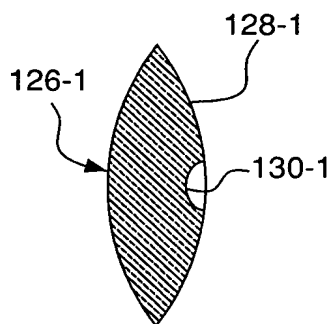

FIG. 14

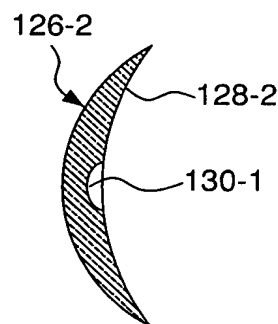

FIG. 15

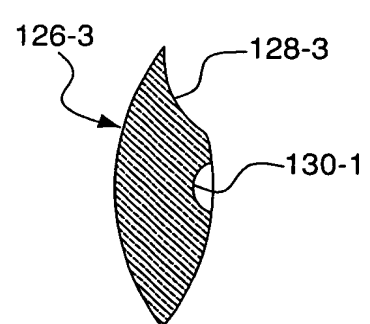

FIG. 16